Diagn Interv Radiol 2023; DOI: 10.5152/dir.2022.211146



Copyright@Author(s) - Available online at dirjournal.org. Content of this journal is licensed under a Creative Commons Attribution-NonCommercial 4.0 International License.

ABDOMINAL IMAGING

LETTER TO THE EDITOR

Less known but important complications and associated anomalies of Abernethy malformation

Ayşe Rüksan Ütebey 🗅 Furkan Ufuk 🖻 Muhammed Raşid Aykota 🕫

Dear Editor,

We read with interest the article "Abernethy malformation: a comprehensive review" by Kumar et al.¹ published in *Diagnostic and Interventional Radiology*. We congratulate the authors for their comprehensive and instructive article on this unusual anomaly. Abernethy malformation is an extremely rare anomaly characterized by portal venous blood passing into the systemic circulation bypassing the liver.^{1,2} Abernethy malformation can cause pulmonary hypertension, hepatic encephalopathy, hepatopulmonary syndrome, and heart failure.² Moreover, Abernethy malformation is associated with multiple congenital anomalies (such as cardiovascular and skeletal anomalies) and acquired complications (such as benign and malignant primary hepatic tumors). Therefore, it is essential to recognize this anomaly and follow up regarding these complications.^{1,2} Although complications and abnormalities accompanying Abernethy malformation are described in detail in Kumar et al.'s¹ article, we would like to make a contribution to this article.

According to the pathophysiology, Abernethy malformation can also cause the following clinical consequences: the decrease in hepatic glucose uptake may increase the blood's glucose level and cause hyperinsulinism and, consequently, hypoglycemia attacks, especially in the pediatric population.^{3,4} Moreover, there are accompanying osteoporosis cases in patients with Abernethy malformation, primarily due to liver enzymes' role in vitamin D metabolism.^{3,5} In addition to the anomalies related to Abernethy malformation stated by Kumar et al.¹ it has been shown in the literature that visceral arterial and venous aneurysms can be found (Figure 1).^{2,6}The awareness of this unusual entity is crucial for the prevention and close monitoring of possible complications, such as abdominal hemorrhage.

KEYWORDS

Cirrhosis, congenital, diagnosis, liver, portal hypertension, portal vein

From the Department of Radiology (A.R.Ü., F.U. ⊠ furkan. ufuk@hotmail.com), Pamukkale University Faculty of Medicine, Denizli, Turkey, Department of Surgery (M.R.A.), Pamukkale University Faculty of Medicine, Denizli, Turkey.

Received 11 March 2021; Accepted 9 January 2022.



Epub: 02.01.2023

Publication date: 29.03.2023

DOI: 10.5152/dir.2022.211146

You may cite this article as: Ütebey AR, Ufuk F, Aykota MR. Less known but important complications and associated anomalies of Abernethy malformation. *Diagn Interv Radiol.* 2023;29(2):410-411.

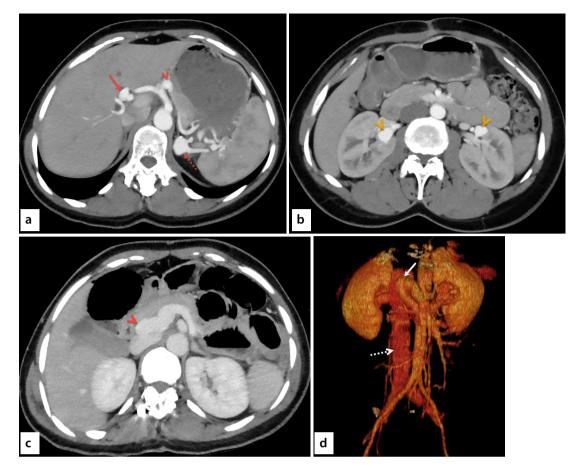

Figure 1. A 29-year-old female was presented to the emergency room with a stab injury. In her medical history, she had scoliosis surgery 12 years ago. Dynamic contrast-enhanced abdominal computed tomography (CT) was obtained. (**a**, **b**) Axial abdominal CT angiography images show multiple visceral arterial aneurysms, including hepatic artery (red arrow), proximal part of the splenic artery (red arrowhead), distal part of the splenic artery (dashed red arrow), and bilateral renal arteries (orange arrowheads). (**c**) Axial contrast-enhanced abdominal CT image in the portal venous phase shows the drainage of portal vein into the vena cava inferior (arrow) and enlargement of the vena cava inferior (dashed arrow).

Conflict of interest disclosure

The authors declared no conflicts of interest.

References

- Kumar P, Bhatia M, Garg A, Jain S, Kumar K. Abernethy malformation: a comprehensive review. *Diagn Interv Radiol.* 2022;28(1):21-28. [CrossRef]
- 2. Ogul H, Bayraktutan U, Yalcin A, et al. Congenital absence of the portal vein in a

patient with multiple vascular anomalies. *Surg Radiol Anat.* 2013;35(6):529-534. [CrossRef]

- Bas S, Guran T, Atay Z, et al. Premature pubarche, hyperinsulinemia and hypothyroxinemia: novel manifestations of congenital portosystemic shunts (Abernethy malformation) in children. *Horm Res Paediatr.* 2015;83(4):282-287. [CrossRef]
- 4. Senniappan S, Pitt K, Shah P, et al. Postprandial hyperinsulinaemic hypoglycaemia secondary to a congenital portosystemic shunt. *Horm Res Paediatr.* 2015;83(3):217-220. [CrossRef]
- Peček J, Fister P, Homan M. Abernethy syndrome in Slovenian children: Five case reports and review of literature. *World J Gastroenterol.* 2020;26(37):5731-5744. [CrossRef]
- Kong Y, Zhang H, Liu C, et al. Abernethy malformation with multiple aneurysms: incidentally found in an adult woman with Caroli's disease. *Ann Hepatol.* 2013;12(2):327-331. [CrossRef]